# Update and review of central retinal vein occlusion

Nikolas J.S. London and Gary Brown

Retina Service, Wills Eye Institute, Thomas Jefferson University, Philadelphia, Pennsylvania, USA

Correspondence to Nikolas J.S. London, MD, Wills Eye Institute, 840 Walnut Street, Suite 1020, Philadelphia, PA 19107, USA Tel: +1 215 928 3300; fax: +1 215 825 2443;

e-mail: nik.london@gmail.com

**Current Opinion in Ophthalmology** 2011, 22:159–165

### Purpose of review

To review the clinical picture of central retinal vein occlusion (CRVO), with an emphasis on recent therapeutic developments.

#### **Recent findings**

The most significant advances with regard to CRVO relate to the establishment of the important role of intravitreal anti-vascular endothelial growth factor and corticosteroids in the treatment of macular edema associated with vein occlusion.

#### Summary

Important objectives on evaluation of a patient presenting with a CRVO include differentiation between ischemic and nonischemic types, identification of any complications, and establishment of a treatment and/or follow-up plan. Macular edema is one of the main causes of vision loss in CRVO, and for the first time we can have effective treatment options for affected patients.

#### Keywords

anti-vascular endothelial growth factor, ischemic, macular edema, nonischemic, vascular

Curr Opin Ophthalmol 22:159–165 © 2011 Wolters Kluwer Health | Lippincott Williams & Wilkins 1040-8738

# Introduction

Central retinal vein occlusion (CRVO) is common retinal vascular disorder [1-3], and a frequent cause of visual morbidity in patients older than 50 years [4]. The 4-year incidence of retinal vein occlusion (RVO) is estimated to be 5/1000 persons aged 65 and older [5]. Although most patients with CRVO are over the age of 50, it can occur in younger patients, commonly termed papillophlebitis. Younger patients frequently have an associated inflammatory cause [6] or coagulopathy [7,8], and deserve particular attention.

# **Clinical features**

CRVO is often a fairly straightforward diagnosis. Patient interview may reveal one or more associated risk factors, including systemic hypertension, diabetes mellitus, and open angle glaucoma [9,10]. Less frequently, patients will have a known coagulopathy [11]. Patients most often present on an urgent basis for sudden, unilateral, painless loss of vision, commonly noticed upon waking. Visual acuity is typically better than 20/200 in cases of nonischemic CRVO, and is 20/400 or worse in cases of ischemic CRVO. It is important to note the presence of an afferent pupillary defect, which is more consistent with an ischemic CRVO. The slit lamp examination is typically unremarkable in acute cases, whereas the fundoscopic examination is striking. A CRVO is characterized by what is often called a 'blood and thunder' appearance with extensive, widespread intraretinal hemorrhages radiating from the optic nerve head, and dilated and tortuous retinal veins (Fig. 1). The retinal hemorrhages may be superficial and flame-shaped, or deeper and dot-blot, and are often a combination of the two. Cotton-wool spots may be present, as well as edema of the optic nerve head and/or macula. Breakthrough vitreous hemorrhage may be present. In chronic cases, collateral vessels can develop on the optic nerve head, and are seen as a positive prognostic sign indicating compensatory perfusion.

# **Differential diagnosis**

Although not always a necessary consideration, the differential diagnosis of CRVO includes ocular ischemic syndrome (OIS), hyperviscosity syndromes (e.g. polycythemia vera, sickle cell disease, leukemia, and multiple myeloma), severe anemia, and advanced hypertensive retinopathy. OIS is probably the most relevant consideration, and is typically associated with mid-peripheral blot-like hemorrhages, iris neovascularization, and ocular pain. OIS is associated with decreased arterial perfusion, a simple test for which consists of applying light digital pressure on the globe and looking for central retinal artery pulsations. Systemic conditions, on the other hand, commonly produce bilateral findings.

1040-8738 © 2011 Wolters Kluwer Health | Lippincott Williams & Wilkins

DOI:10.1097/ICU.0b013e3283459737

Copyright © Lippincott Williams & Wilkins. Unauthorized reproduction of this article is prohibited.

## **Perfusion status**

CRVO is classified into two clinical types, and it is important to differentiate between the more common nonischemic CRVO and the less common ischemic CRVO [12,13]. Nonischemic CRVO accounts for approximately 75% of all cases, and is typically associated with less severe retinal findings, better visual acuity, the lack of an afferent pupillary defect, and a lack of cottonwool spots [14,15]. The Central Vein Occlusion Study (CVOS) classified CRVOs into perfused, nonperfused, or indeterminate, based on the amount of amount of retinal nonperfusion on wide-field intravenous fluorescein angiography (IVFA) [14]. A CRVO was called perfused if there were fewer than 10 disc areas of retinal capillary nonperfusion. In contrast, ischemic CRVOs demonstrate more severe findings with extensive hemorrhages, cotton-wool spots, and edema of the macula and optic nerve head. Patients commonly have visual acuity worse than 20/400 as well as an afferent pupillary defect. IVFA reveals 10 or more disc areas of retinal nonperfusion. If the amount of retinal hemorrhage is extensive, it may be

#### Key points

- Central retinal vein occlusion is a common and dramatic cause of visual loss.
- Risk factors include age, systemic hypertension, open angle glaucoma, and diabetes mellitus.
- In younger patients, inflammatory causes and coagulopathy are considered.
- First-line management for macular includes monthly intravitreal anti-vascular endothelial growth factor injections.

difficult to determine the disc areas of angiographic nonperfusion. Such cases are often labeled 'indeterminate'. Whereas most practitioners go by the criteria described by the CVOS, the means of distinguishing between nonischemic and ischemic CRVO is somewhat controversial. Other methods include Goldmann perimetry in which eyes with nonischemic CRVO more frequently can see the I-2e target whereas eyes which see only the V-4e target or worse are likely ischemic, and electroretinography (ERG) in which eyes with an

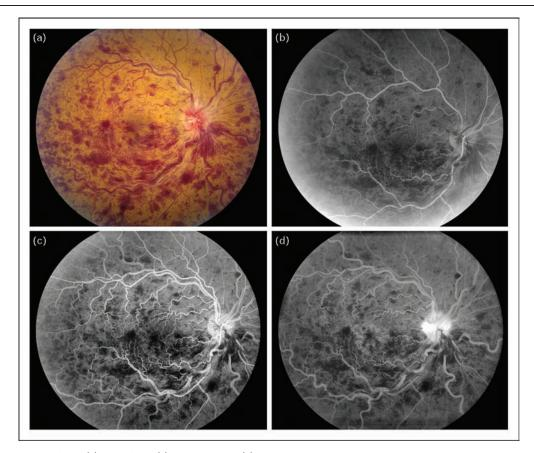

(a) Color fundus photograph and (b) early-phase, (c) mid-phase, and (d) late-phase fluorescein angiogram images of a patient with a central retinal vein occlusion. Note the diffuse intraretinal hemorrhages in all four quadrants, erythema and edema of the optic nerve head, dilated and tortuous retinal veins, and late cystoid leakage in the angiogram, consistent with macular edema. This figure shows a 68-year-old woman presenting with a visual acuity of count fingers at 6 ft.

#### Figure 1 Fundus photograph and fluorescein angiogram images

ischemic often have a b-wave amplitude less than 60% of normal [13,16]. However, these modalities are rarely necessary to distinguish between CRVO types.

The distinction between ischemic and nonischemic CRVO is particularly important for patient counseling regarding the prognosis. Eyes with nonischemic CRVO do substantially better than eyes with ischemic CRVO with better visual outcomes. Although both types may develop macular edema, it is typically more severe and less responsive to treatment in ischemic CRVO. Moreover, only ischemic CRVOs are at risk for the development of one of the most devastating complications, rubeosis and neovascular glaucoma. Notably, however, in the CVOS approximately one-third of eyes that were initially labeled nonischemic converted to an ischemic CRVO at 3 years [17], termed an 'ischemic transformation'. This condition was most often seen in the first 4 months of follow-up [15,17].

## Complications and causes of vision loss

The vast majority of vision loss associated with CRVO results from the main complications, macular edema and intraocular neovascularization. Macular edema results in vascular damage and is present to some degree in nearly all cases of CRVO. CRVO-associated macular edema can often be easily identified on clinical exam, and should be further documented and quantified using intravenous IVFA (Fig. 1b-d) and optical coherence tomography (OCT, Fig. 2). Recent recognition of the utility of intraocular anti-vascular endothelial growth factor (VEGF) has made the documentation of baseline macular edema even more important. Persistent macular edema can lead to profound, permanent loss of vision.

The more dramatic complication associated with CRVO is the development of intraocular neovascularization. Eyes with ischemic CRVO may develop neovascularization of the iris or angle, which may in turn lead to the development of neovascular glaucoma. There is a direct correlation between the severity of ischemia and the risk of developing neovascularization. In the CVOS, anterior segment neovascularization was defined as 2 or more clock hours of iris neovascularization or any angle neovascularization [15]. This condition developed in 16% of eyes with 10-29 disc areas of retinal nonperfusion, and in over half (52%) of eyes with 75 or more disc areas of nonperfusion [15]. Retinal or optic nerve head neovascularization is rare. It is important to differentiate between optic nerve head neovascularization and collaterals. Collaterals are compensatory channels that develop to provide blood supply from the choroidal or pial circulation to obstructed vessels on the nerve head. They appear as tortuous loops as opposed to a lacy frond of neovascular tissue, and typically do not leak on IVFA.

Figure 2 Fundus photographs and corresponding horizontal optical coherence tomography images

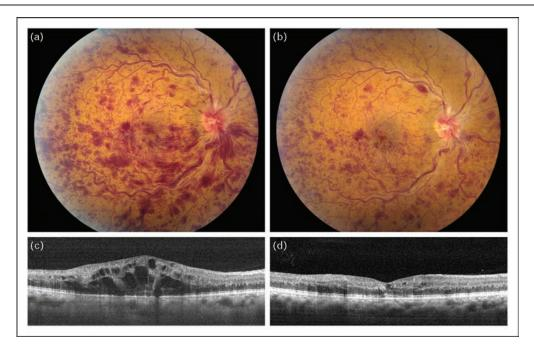

Color fundus photographs and corresponding horizontal OCT images of the same patient depicted in Fig. 1 at presentation (a and c) and 1 month later. The patient received an intravitreal injection of bevacizumab on presentation. Note the dramatic resolution of intraretinal hemorrhages (b) as well as intraretinal edema (d). Her visual acuity improved from count fingers at 6 feet at baseline to 20/100 at 1 month. OCT, optical coherence tomography.

Other causes of vision loss include epiretinal membrane formation and optic atrophy.

## Pathophysiology

CRVO is believed to result from thrombotic occlusion of the central retinal vein at or just posterior to the lamina cribrosa [18]. The pathogenesis of this disease is not fully understood, is likely multifactorial, and varies according to the clinical scenario. At the lamina cribrosa, the central retinal vein and artery share a common adventitial sheath and any atherosclerotic change in the artery may result in a narrowing of the venous lumen. This is in addition to the baseline narrowing associated with passage through the lamina. Glaucomatous cupping, nerve head swelling, and orbital disorders may also contribute to mechanical compression of the vein. Additionally, hemodynamic abnormalities may also increase the risk of thrombus formation [19].

Whatever the cause, occlusion of the central retinal vein results in increased intravascular pressure, reduced retinal blood flow, and retinal ischemia. Retinal ischemia, in turn, leads to the production of inflammatory mediators, including VEGF, which increase capillary permeability and promote neovascularization.

## Work-up and diagnosis

After a thorough history, paying particular attention to the duration of vision loss, presence of risk factors, and previous interventions, all patients should undergo a complete ocular examination, including visual acuity, intraocular pressure (IOP), pupillary reactions, undilated examination of the iris, gonioscopy, slit lamp examination of the anterior and posterior segments, and indirect examination of the posterior segment. Although often overlooked, gonioscopy is an important part of the examination [20]. Possible findings have been discussed above.

Most cases are easily diagnosed upon history and examination, and do not require further diagnostic evaluation. Patients under the age of 50 years, however, more commonly have an inflammatory or coagulopathic association which warrants a basic work-up including a complete blood count, lipid profile, basic metabolic panel, fasting serum glucose and/or glucose tolerance test, serum protein electrophoresis, and syphilis serologies. Workup for a coagulopathy may include activated protein C resistance, lupus anticoagulant, antithrombin III, prothrombin 20210 gene mutation, protein C, protein S, and anticardiolipin antibodies.

In addition to examination findings, IVFA is important to help differentiate between ischemic and nonischemic CRVO. In cases with substantial retinal hemorrhage, IVFA may reveal little information. Such cases should be assumed to be ischemic until proven otherwise.

OCT is important to obtain in all patients where treatment is being considered. Most cases of CRVO are associated with some degree of macular edema. OCT enables you to document even subtle edema and to follow resolution with treatment.

Electroretinography is not typically obtained, but may be considered when the type of CRVO is in doubt and differentiation is desired. As CRVO primarily affects the circulation of the inner retina, the b-wave amplitude is decreased relative to that of the a-wave [13].

#### Management

CRVO treatment regimens are more directed toward the complications, if present, than toward the vein occlusion itself. It is important, however, to counsel patients on the importance of minimizing risk factors in order to minimize the risk of vein occlusion in the same or fellow eye. This includes appropriate management of open angle glaucoma, hypertension, and any underlying inflammatory disorder or coagulopathy. Treatment for the typical patient is variably advocated, and may include a daily aspirin, systemic anticoagulation, anti-inflammatory agents, isovolemic hemodilution [21,22], and plasmapheresis. Along with risk factor reduction, most providers advise a daily aspirin along with a healthy diet and daily exercise. During treatment, patients are typically followed on a 4-6-week basis, depending on the treatment modality as well as the clinical course.

Recent progress has drastically changed the management of macular edema associated with CRVO. On the basis of the recently published results of the SCORE and CRUISE trials, intravitreal anti-VEGF agents have been established as the front-line therapy for the treatment of macular edema associated with CRVO (Fig. 2) [23<sup>••</sup>,24<sup>•</sup>], followed by intravitreal triamcinolone acetonide [25<sup>••</sup>,26]. The newest addition to the armamentarium, the dexamethasone sustained-release implant (Allergan Inc., Irvine, California, USA) also shows promise in particular scenarios [27<sup>•</sup>]. These trials will be reviewed in detail.

## CRUISE

CRUISE (Ranibizumab for the Treatment of Macular Edema after Central Retinal Vein OcclUsIon Study: Evaluation of Efficacy and Safety) compared ranibizumab with sham in patients with macular edema secondary to CRVO [23<sup>••</sup>]. In CRUISE, 392 patients were randomized to 6 monthly injections of ranibizumab 0.3 mg, ranibizumab 0.5 mg, or sham. Ranibizumab-treated patients fared significantly better than sham-treated patients, gaining an average of nearly three lines of visual acuity at 6 months compared with less than a single letter. Adverse events were uncommon. Bevacizumab was not studied in CRUISE, but is felt to have similar efficacy.

In clinical practice, intravitreal anti-VEGF injections are the first-line of treatment offered to patients with macular edema associated with CRVO. The best treatment regimen has not been established. Many providers give a series of monthly injections until edema is resolved (a minimum of 3), followed by either as needed treatment as indicated by the reappearance of macular edema, a drop in visual acuity, or the development of neovascularization. The clinical effectiveness of a treat-and-extend compared with as-needed treatment is currently being investigated.

## SCORE

The Standard Care versus Corticosteroid for Retinal Vein Occlusion (SCORE) trial was a phase III multicenter clinical trial that compared IVTA with the current standard of care (observation) for patients with macular edema associated with CRVO (n = 271) [25<sup>••</sup>]. Patients treated with IVTA were five times more likely to regain substantial vision after 1 year. At month 12, 7% of patients in the observation arm gained 15 or more ETDRS letters, compared with 27%, and 26% in the 1 and 4 mg IVTA groups, respectively. Interestingly, the rates of elevated IOP and cataract were similar for the observation and 1 mg groups, but higher in the 4 mg group.

In clinical practice, IVTA is a second-line agent, typically reserved for anti-VEGF nonresponders, for uninsured patients who cannot afford bevacizumab, or for those seeking a longer interval between injections. IVTA lasts on the order of 3 months, where bevacizumab is typically repeated every 6 weeks and ranibizumab is repeated every 4 weeks. IVTA is relatively contraindicated in patients with preexisting glaucoma because of the possibility of steroid-induced ocular hypertension, as well as in phakic patients because of the concern regarding the acceleration of cataract formation.

## Ozurdex

The newest intravitreal option is the dexamethasone drug-delivery system (dex-DDS) marked by Allergan (Irvine, California, USA). The dex-DDS was recently approved by the FDA for the treatment of macular edema associated with retinal vein occlusion, based on the results of two simultaneous phase III trials [27<sup>•</sup>]. The trials enrolled 1267 patients with best-corrected visual acuity (BCVA) between 20/50 and 20/200 secondary to chronic intraretinal edema. In the 6-month primary phase, patients were randomized 1:1:1 to receive either a 700-µg dexamethasone implant (n = 427), a 350-µg dexamethasone implant (n = 423). Baseline and demographic characteristics were

similar for each of the groups. The dex-DDS produced significantly greater and more rapid improvement in vision compared with sham treatment. Compared with sham, patients treated with the dex-DDS experienced a three-line gain in BCVA by day 60 in 29% of patients compared with 11% of sham-treated patients (P < 0.001). The gain in acuity peaked at month 2 with nearly 30% of patients in the dexamethasone-treated groups gaining three or more lines compared with only 11% of sham-treated patients (P < 0.001). This difference between the dexamethasone and sham-treated groups persisted through month 3. For the most part, the dex-DDS was well tolerated.

In clinical practice, the dex-DDS is used infrequently. The general impression is that the benefits of the implant do not outweigh its high cost (approximately US\$ 2000), particularly given a comparable duration of action comparable with intravitreal triamcinolone acetate (IVTA). The dex-DDS may hold promise in vitrectomized eyes where the clearance of other medications is relatively rapid. Other potential scenarios include use in patients with severe disease and/or in combination with other therapies.

#### Laser photocoagulation

The CVOS showed us that macular grid photocoagulation is not indicated for eyes with macular edema associated with CRVO [14,17]. Although effective in reducing angiographic edema, grid laser did not improve final visual outcome.

Panretinal laser photocoagulation (PRP) is useful for the treatment of neovascular complications associated with CRVO. However, the CVOS demonstrated that prophylactic PRP is not indicated and instead PRP should be administered after the onset of iris neovascularization to prevent neovascular glaucoma [14,15,17].

#### Surgical intervention

A variety of surgical approaches for the treatment of CRVO have been described, including chorioretinal venous anastomosis formation [28°,29–32], radial optic neurotomy [33–36,37°], and pars plana vitrectomy [38–40]. These approaches have met with variable success and do not have a prominent role in the management of CRVO. In the event of a nonclearing vitreous hemorrhage, pars plana vitrectomy may be offered [41].

## Follow-up

Follow-up is variable depending upon the clinical scenario and treatment regimen. In general, all eyes with ischemic or indeterminate CRVO are followed monthly for at least 6 months, monitoring for the development of neovascularization. These patients should be monitored with undilated slit lamp examination and gonioscopy at each visit. Patients with very good initial visual acuity  $(\geq 20/40)$  can be seen every 2 months for 6 months, and then yearly. Patients with acuity between 20/50 and 20/200 should be seen monthly for 6 months, increasing the interval between visits based on the clinical scenario. Any patient who experiences a significant visual decline should be monitored more closely. One exception to the above follow-up schedule regards patients being treated with intravitreal bevacizumab, who may be seen at 6-week intervals, if that is their treatment interval.

## Conclusion

CRVO is an important case of visual loss, particularly in elderly patients with one or more risk factors. Both the symptoms and clinical picture can be dramatic, and the analogy made to patients is often that of a 'stroke' in the eye. Whether or not this analogy is appropriate, it underscores the unheralded, sudden nature of its onset, as well as the emotional impact on the patient. Although we still cannot predict, prevent, or directly treat CRVO with great clinical effect, we are fortunate to have recently gained several powerful means of treating the visionthreatening complications. In particular, anti-VEGF medications have drastically changed the visual outcome for affected patients. The future holds great promise as the most effective treatment regimens, modalities, and combinations of modalities are discovered.

#### Acknowledgements

The authors would like to thank the staff of Mid Atlantic Retina.

#### References and recommended reading

Papers of particular interest, published within the annual period of review, have been highlighted as:

of special interestof outstanding interest

Additional references related to this topic can also be found in the Current World Literature section in this issue (pp. 206-207).

- Hayreh SS, Zimmerman MB, Podhajsky P. Incidence of various types of retinal vein occlusion and their recurrence and demographic characteristics. Am J Ophthalmol 1994; 117:429–441.
- 2 Mitchell P, Smith W, Chang A. Prevalence and associations of retinal vein occlusion in Australia. The Blue Mountains Eye Study. Arch Ophthalmol 1996; 114:1243–1247.
- 3 Klein R, Klein BE, Moss SE, Meuer SM. The epidemiology of retinal vein occlusion: the Beaver Dam Eye Study. Trans Am Ophthalmol Soc 2000; 98:133-141; discussion 41-43.
- 4 Gutman FA. Evaluation of a patient with central retinal vein occlusion. Ophthalmology 1983; 90:481-483.
- 5 David R, Zangwill L, Badarna M, Yassur Y. Epidemiology of retinal vein occlusion and its association with glaucoma and increased intraocular pressure. Ophthalmologica 1988; 197:69–74.
- 6 Fong AC, Schatz H. Central retinal vein occlusion in young adults. Surv Ophthalmol 1993; 37:393-417.
- 7 Gottlieb JL, Blice JP, Mestichelli B, et al. Activated protein C resistance, factor V Leiden, and central retinal vein occlusion in young adults. Arch Ophthalmol 1998; 116:577–579.
- 8 Lahey JM, Tunc M, Kearney J, et al. Laboratory evaluation of hypercoagulable states in patients with central retinal vein occlusion who are less than 56 years of age. Ophthalmology 2002; 109:126–131.
- Risk factors for central retinal vein occlusion. The Eye Disease Case Control Study Group. Arch Ophthalmol 1996; 114:545–554.

- 10 Lindblom B. Open angle glaucoma and noncentral retinal vein occlusion the chicken or the egg? Acta Ophthalmol Scand 1998; 76:329–333.
- 11 Arend O, Remky A, Jung F, et al. Role of rheologic factors in patients with acute central retinal vein occlusion. Ophthalmology 1996; 103: 80-86.
- 12 Hayreh SS. Classification of central retinal vein occlusion. Ophthalmology 1983; 90:458–474.
- 13 Hayreh SS, Klugman MR, Beri M, et al. Differentiation of ischemic from nonischemic central retinal vein occlusion during the early acute phase. Graefes Arch Clin Exp Ophthalmol 1990; 228:201–217.
- 14 A randomized clinical trial of early panretinal photocoagulation for ischemic central vein occlusion. The Central Vein Occlusion Study Group N report. Ophthalmology 1995; 102:1434–1444.
- 15 Baseline and early natural history report. The Central Vein Occlusion Study. Arch Ophthalmol 1993; 111:1087–1095.
- 16 Larsson J, Andreasson S, Bauer B. Cone b-wave implicit time as an early predictor of rubeosis in central retinal vein occlusion. Am J Ophthalmol 1998; 125:247–249.
- 17 Natural history and clinical management of central retinal vein occlusion. The Central Vein Occlusion Study Group. Arch Ophthalmol 1997; 115:486– 491.
- 18 Green WR, Chan CC, Hutchins GM, Terry JM. Central retinal vein occlusion: a prospective histopathologic study of 29 eyes in 28 cases. 1981. Retina 2005; 25 (5 Suppl.):27–55.
- 19 Abu El-Asrar AM, Abdel Gader AG, Al-Amro S, Al-Momen AK. Hypercoagulable states in patients with retinal venous occlusion. Doc Ophthalmol 1998; 95:133-143.
- 20 Browning DJ, Scott AQ, Peterson CB, et al. The risk of missing angle neovascularization by omitting screening gonioscopy in acute central retinal vein occlusion. Ophthalmology 1998; 105:776-784.
- 21 Hansen LL, Wiek J, Wiederholt M. A randomised prospective study of treatment of nonischaemic central retinal vein occlusion by isovolaemic haemodilution. Br J Ophthalmol 1989; 73:895–899.
- 22 Wolf S, Arend O, Bertram B, *et al.* Hemodilution therapy in central retinal vein occlusion. One-year results of a prospective randomized study. Graefes Arch Clin Exp Ophthalmol 1994; 232:33–39.
- Brown DM, Campochiaro PA, Singh RP, et al. Ranibizumab for macular
  edema following central retinal vein occlusion: six-month primary end point results of a phase III study. Ophthalmology 2010; 117:1124.e1-1133.e1.

This article described the results of the CRUISE trial which described the impressive efficacy of ranibizumab for the treatment of macular edema associated with CRVO.

- Kinge B, Stordahl PB, Forsaa V, et al. Efficacy of ranibizumab in patients with macular edema secondary to central retinal vein occlusion: results from the sham-controlled ROCC study. Am J Ophthalmol 2010; 150:310–314.
- Kinge et al. present similar results as the CRUISE study.
- Ip MS, Scott IU, VanVeldhuisen PC, et al. A randomized trial comparing
  the efficacy and safety of intravitreal triamcinolone with observation to treat vision loss associated with macular edema secondary to central retinal vein occlusion: the Standard Care vs Corticosteroid for Retinal Vein Occlusion (SCORE) study report 5. Arch Ophthalmol 2009; 127:1101–1114.

Ip *et al.* present the results from the multicenter randomized clinical trial, SCORE-CRVO. The data established the efficacy of intravitreal triamcinolone for macular edema associated with CRVO.

- 26 Jonas JB, Akkoyun I, Kamppeter B, et al. Intravitreal triamcinolone acetonide for treatment of central retinal vein occlusion. Eur J Ophthalmol 2005; 15:751-758.
- 27 Haller JA, Bandello F, Belfort R Jr, et al. Randomized, sham-controlled
- trial of dexamethasone intravitreal implant in patients with macular edema due to retinal vein occlusion. Ophthalmology 2010; 117:1134e3– 1146e3.

Although not as impressive as the results from trials regarding anti-VEGF, this study showed that the dexamethasone DDS results in significantly faster resolution of macular edema compared with observation.

McAllister IL, Gillies ME, Smithies LA, et al. The Central Retinal Vein Bypass
 Study: a trial of laser-induced chorioretinal venous anastomosis for central retinal vein occlusion. Ophthalmology 2010; 117:954–965.

This study provides positive data regarding the role of chorioretinal anastomosis in treating CRVO. However, this procedure has not been met with universal appeal.

29 McAllister IL, Douglas JP, Constable IJ, Yu DY. Laser-induced chorioretinal venous anastomosis for nonischemic central retinal vein occlusion: evaluation of the complications and their risk factors. Am J Ophthalmol 1998; 126:219– 229.

- 30 Fekrat S, Goldberg MF, Finkelstein D. Laser-induced chorioretinal venous anastomosis for nonischemic central or branch retinal vein occlusion. Arch Ophthalmol 1998; 116:43–52.
- 31 Aktan SG, Subasi M, Akbatur H, Or M. Problems of chorioretinal venous anastomosis by laser for treatment of nonischemic central retinal vein occlusion. Ophthalmologica 1998; 212:389–393.
- 32 Browning DJ, Rotberg MH. Vitreous hemorrhage complicating laser-induced chorioretinal anastomosis for central retinal vein occlusion. Am J Ophthalmol 1996; 122:588–589.
- 33 Vasco-Posada J. Modification of the circulation in the posterior pole of the eye. Ann Ophthalmol 1972; 4:48–59.
- 34 Opremcak EM, Bruce RA, Lomeo MD, et al. Radial optic neurotomy for central retinal vein occlusion: a retrospective pilot study of 11 consecutive cases. Retina 2001; 21:408–415.
- 35 Opremcak EM, Rehmar AJ, Ridenour CD, Kurz DE. Radial optic neurotomy for central retinal vein occlusion: 117 consecutive cases. Retina 2006; 26:297– 305.
- 36 Callizo J, Kroll P, Mennel S, et al. Radial optic neurotomy for central retinal vein occlusion: long-term retinal perfusion outcome. Ophthalmologica 2009; 223:313–319.

- **37** Skevas C, Wagenfeld L, Feucht M, *et al.* Radial optic neurotomy in central • retinal vein occlusion does not influence ocular hemodynamics. Ophthalmo-
- logica 2011; 225:41-46. In theory, radial optic neurotomy is therapeutic for CRVO by affecting the ocular microcirculation. This study used color doppler imaging to evaluate this, revealing that the microcirculation is not significantly affected.
- 38 Park DH, Kim IT. Long-term effects of vitrectomy and internal limiting membrane peeling for macular edema secondary to central retinal vein occlusion and hemiretinal vein occlusion. Retina 2010; 30:117-124.
- 39 DeCroos FC, Shuler RK Jr, Stinnett S, Fekrat S. Pars plana vitrectomy, internal limiting membrane peeling, and panretinal endophotocoagulation for macular edema secondary to central retinal vein occlusion. Am J Ophthalmol 2009; 147:627e1-633e1.
- 40 Mandelcorn MS, Mandelcorn E, Guan K, Adatia FA. Surgical macular decompression for macular edema in retinal vein occlusion. Can J Ophthalmol 2007; 42:116–122.
- 41 Yeshaya A, Treister G. Pars plana vitrectomy for vitreous hemorrhage and retinal vein occlusion. Ann Ophthalmol 1983; 15:615–617.